

## **Bell's Palsy- An Enigma**

### **Authors**

**Dr Vinayak Rai**  
PG Student

Department of Oral Medicine and Radiology,

Rama Dental College, Kanpur  
E-mail Id: vr9vinayak@gmail.com

Mobile No. 9411052121

**Dr Vishal Mehrotra**

Professor and HOD,

Department of Oral Medicine and Radiology,

Rama Dental College, Kanpur

Email id: [vishal4march@rediffmail.com](mailto:vishal4march@rediffmail.com)  
Mobile no. +919956575812

**Dr Rahul Srivastava**

Professor

Department of Oral Medicine and Radiology,

Rama Dental College, Kanpur

Email id: [rahul\\_osmf@yahoo.com](mailto:rahul_osmf@yahoo.com)

Mobile no.+919450326179

**Dr Shazia Aslam**

PG Student

Department of Oral Medicine and Radiology,

Rama Dental College, Kanpur

E-mail Id: shazaslam233@gmail.com

Mobile No. 9838727635

**Corresponding Author:**

Dr Vinayak Rai  
PG Student

Department of Oral Medicine and Radiology,

Rama Dental College, Kanpur

E-mail Id: vr9vinayak@gmail.com

Mobile No. 9411052121

**Abstract:**

*Introduction: Bell's palsy is defined as an idiopathic unilateral facial nerve paralysis, usually self-limiting. Bell's palsy was first described by Charles Bell and is the most common cause of acute facial nerve paralysis (>80%). Immune, infective and ischemic mechanisms are all believed to play a vital in the development of Bell's palsy, but the precise cause remains unclear. From corticosteroids to botulinum injections, wide therapeutic approaches have been employed for treating Bell's palsy.*

*Here, a case management and brief review of bell's palsy is discussed.*

*Case report: We report here a case of a 22-year-old patient visited the department of oral medicine and radiology with a chief complain of weakness in left side of face since 4 years Conclusion: The aetiology is still unknown, viral infection, vascular ischemia and autoimmune disorders have all been postulated as possible mechanisms. It is believed that that the signs and symptoms should be diagnosed at earliest in consistent with Bell's palsy so as to avoid misdiagnosis and associated complications*

**Keywords:** Palsy, Idiopathic, Ischemic, Botulinum.

**Introduction**

Bell's palsy is the paralysis or severe weakness of the nerve that controls the facial muscles on the side of the face the facial nerve or seventh cranial nerve. Patients typically find they suddenly cannot control their facial muscles, usually on one side. A relatively rare condition Bell's palsy has an annual incidence of 11 to 40 cases per 100 000 population. It more commonly affects people over 15 and less than 60 years of age with both genders affected.

equally.<sup>1</sup>Bell's palsy is an acute-onset peripheral facial neuropathy and is the most common cause of lower motor neuron facial palsy and cranial mono neuropathy. The clinical presentation of the disorder is a rapid onset, unilateral, lower motor neuron-type facial weakness with accompanying symptoms of post auricular pain, dysgeusia, subjective change in facial sensation and hyperacusis. Despite extensive study of the condition, the exact pathogenesis of Bell's palsy is still controversial. Infection (herpes simplex type-1), nerve compression and autoimmunity may all play a role, yet the

exact sequence and magnitude of these influences remains unclear.<sup>2</sup> The recurrence rate is 12%, with a 36% recurrence rate on the same side. Risk factors include diabetes, hypertension, hypothyroidism, obesity and a compromised immune system. A family history is present in 4-8%. Multiple recurrences are rare, and recurrence does not seem to be correlated with prognosis. Rarely, it can occur bilaterally. The prognosis is largely favorable. Management of Bell's palsy is controversial, because as many as two-thirds of patients recover spontaneously. Bell's palsy is normally treated using corticosteroids (prednisolone 1mg/kg) with or without antiviral agent (Acyclovir) and supplemented with vitamin B, physiotherapy and eye care.<sup>3</sup>Treatment for Bell's palsy is etiology-driven if a specific case is identified. Most patients with Bell's palsy recover without treatment 71% achieve complete recovery, 84% achieve near normal function. However, 15% will be left with long-lasting sequelae, like poor recovery of facial muscle control and experience facial disfigurement, psychological trauma, and facial pain 1

which can cause considerable psychological distress.<sup>4,5</sup> A case report on bell's palsy along with brief review and management is discussed.

### Case report

A 22-year-old patient visited the department of oral medicine and radiology with a chief complain of weakness in left side of face since 4 years. Patient gave the history of facial weakness on left side and difficulty in closing his left eye and had on and off watery discharge. He complains of mild drooling also. On inspection asymmetry of the face was seen there was absent wrinkling of left forehead and there was inability to close left eye and his mouth was deviated to right side and patient was also unable to blow out his cheeks. On the basis of history and clinical examination a provisional diagnosis of grade V lower motor neuron facial nerve palsy with idiopathic cause was given.



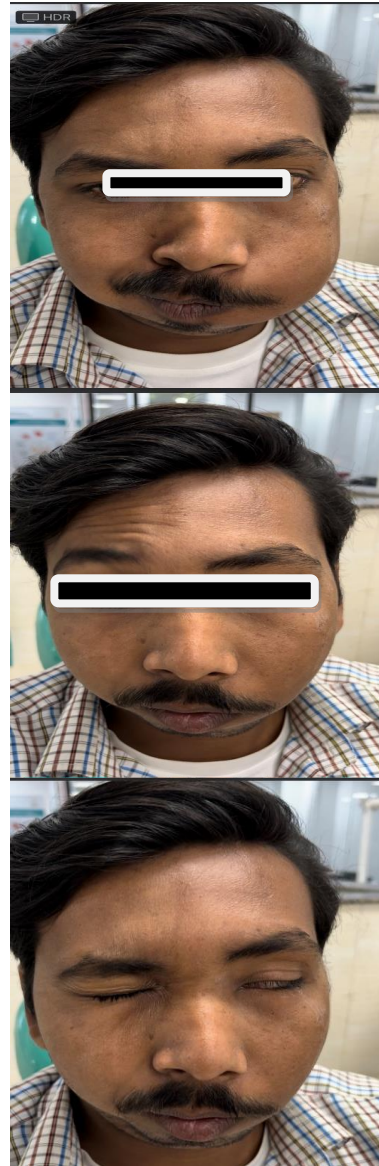

On Extraoral examination asymmetry of the face was seen there was absent wrinkling of left forehead and there was inability to close left eye and his mouth was deviated to right side and patient was also unable to blow out his cheeks.

**Provisional diagnosis:** On the basis of history and clinical examination a provisional diagnosis of grade V lower motor neuron facial nerve palsy with idiopathic cause was given.

**Differential diagnosis:**

Syndromes associated with facial paralysis Stroke, Syphilis, Lyme Disease, Granulomatous Disease, Otitis media, Multiple Sclerosis

The patient was advised for OPG, CT head and neck, MRI brain. The Patient was referred to the department of oral and maxillofacial surgery for further evaluation and opinion.

### Discussion

Sir Charles Bell originally described this condition in 1821 as an acute-onset, idiopathic facial paralysis resulting from a dysfunction anywhere along the peripheral part of the facial nerve from the level of the pons distally. The exact cause of Bell's palsy is unknown but many theories are put forward like a virus similar to Herpes simplex or zoster, physiologic compression of the nerve due to arteriospasm, venous congestion or ischemia, and narrowing of the bony canal. Many case reports support a familial tendency suggesting the inheritance of an aberrant facial canal.<sup>6</sup> The clinical features of Bell's palsy includes difficult or unable to close one of the eyelids, irritation in the eye because it does not blink and becomes too dry. Changes in the amount of tears the eye produces, drooping of corner of mouth on affected side, drooling from one side of the mouth. Decrease in salivary levels, difficulty with facial expressions, altered taste sensation, an affected ear may lead to sensitivity to sound, hyperacusis, pain in front or behind the ear on the affected side, headache.<sup>1</sup> The most widely used systems for recording the severity of Bell's palsy are the House-Brackmann (HB) scale or the Facial Nerve Grading Scale (also known as the Sunnybrook system). House-

Brackmann has given different grading system in order to assess the degree of nerve damage which ranges from grade I to VI.

### Grade I - Normal facial function.

#### Grade II- Mild dysfunction-

Characteristics include Slight weakness is noted on close inspection, Slight synkinesis may be present, Normal symmetry and tone are noted at rest, Forehead motion is moderate to good, Complete eye closure is achieved with minimal effort, Slight mouth asymmetry is noted.

#### Grade III - Moderate dysfunction-

The characteristics includes an obvious, but not disfiguring, difference is noted between the 2 sides, A noticeable, but not severe, synkinesis, contracture, or hemifacial spasm is present, Normal symmetry and tone are noted at rest, Forehead movement is slight to moderate, Complete eye closure is achieved with effort, A slightly weak mouth movement is noted with maximal effort.

#### Grade IV- Moderately severe dysfunction-

Signs include an obvious weakness and/or disfiguring asymmetry is noted, Symmetry and tone are normal at rest, No forehead motion is observed, Eye closure is incomplete, an asymmetrical mouth is noted with maximal effort.

#### Grade V- Severe dysfunction-

Characteristics includes only a barely perceptible motion is noted, Asymmetry is noted at rest, No forehead motion is observed, Eye closure is incomplete, mouth movement is only slight.

#### Grade VI: Total paralysis with Gross asymmetry and No movement-

In this

system, grades I and II are considered good prognosis, grades III and IV represent moderate dysfunction, and grades V and VI describe poor results.<sup>7</sup>

The differential diagnosis for facial palsy is broad, and misdiagnosis is common. Causes of facial palsy may be divided into congenital and acquired aetiologies. Congenital causes include genetic syndromes, birth-related trauma and isolated disorders of development (e.g., developmental hypoplasia of facial muscles). Acquired causes include infective (VZV, Lyme disease, mycobacterium tuberculosis, HIV), traumatic (iatrogenic or head trauma), inflammatory (vasculitis, sarcoidosis, autoimmune disease), neoplastic (benign or malignant) and cerebrovascular causes.<sup>2</sup> Diagnosis of Bell's palsy depends on clinical signs, symptoms and evaluation to exclude other possible causes of facial paralysis. Patients who have persistent clinical signs without improvement in facial paresis after 4 weeks, involvement of other cranial nerves or a second episode of palsy require further investigations.<sup>8</sup> No specific laboratory test confirms the diagnosis of facial paralysis, its assessment remains clinical. A detailed history and thorough clinical examination should be carried out in those patients. The aims of treatment in the acute phase of facial paralysis include strategies to speed recovery and to prevent corneal complications. Eye care includes eye patching and lubrication to protect the cornea from drying and abrasion secondary to poor lid closure and reduced tearing. Lubricating drops should be applied frequently during the day and an eye ointment should be used at night.

Patients should be advised to use artificial tears to keep the eyes moist and prevent exposure keratitis. During the day, sunglasses are indicated, and dirty, noxious fumes should be avoided. During sleep, an ophthalmic ointment should be used. Strategies to speed recovery include physical therapy, corticosteroids and antiviral agents.<sup>9</sup> The main goal of treatment is to improve the function of the facial nerve and reduce neuronal damage. In most of the cases, no treatment is required as it can spontaneously recover by itself. In the cases which are diagnosed at late stage or which requires treatment can be achieved with pharmacological, non-pharmacological or surgical means. Most of the patients can be treated with tapering dose of Prednisolone along with the antiviral drugs depending on the cause of onset of the Bell's palsy. According to the American Academy of Neurology [AAN] guidelines 2012, recommended dose of prednisone is 1 mg/kg or 60 mg/day for 6 days, followed by a taper, for a total of 10 days. But the steroids should be given cautiously in pregnancy, Diabetes mellitus, Renal or hepatic dysfunction and especially in the children's who are in the growth period.<sup>7</sup> The most common treatment modality for Bell's palsy is corticosteroids, due to the fact that the mechanism of injury is inflammatory-mediated nerve damage. Recent studies shows significant treatment benefits in terms of both gain of complete recovery and reduction of long-term sequelae. Steroid treatment should be started within 72 hours of the onset of symptoms. Options include 25mg twice daily for ten days or 60mg daily for five days, followed by a daily reduction in dose of 10mg for a total treatment time of 10 days. Although a

viral aetiology is well documented in Bell's palsy, there is currently no good evidence for antiviral agents (valaciclovir / acyclovir), either alone or in addition to a corticosteroid. It should be highlighted that although treatment with a corticosteroid plus an antiviral agent may lead to slightly higher recovery rates at three and six months compared to treating with a corticosteroid alone, the difference was not statistically significant.<sup>3</sup>

Facial exercises by physiotherapist is recommended and performed while standing in front of a mirror and include trying to raise the eyebrows, opening and closing the eyes, blowing, and whistling, 5 times each, three times per day. The late phase of treatment is directed toward treating any residual facial movement deficit, and address in synkinesis, facial contractures, or autonomic dysfunction such as crocodile tears or hemi facial spasm. It is important for patients with Bell palsy to have a well-trained physiotherapist in the surrounding team to start training early after onset with correct activity. Facial exercises facilitate the return of intended facial movement patterns and eliminating unwanted patterns of facial movement and expression.<sup>10</sup>

### Conclusion

Although its aetiology is still unknown, viral infection, vascular ischemia and autoimmune disorders have all been postulated as possible mechanisms. Early recognition of signs and symptoms in consistent with Bell's palsy is important to avoid misdiagnosis. Differential diagnosis is essential to guide treatment in Bell's palsy. If the patient does not recover within the expected timeframe, imaging must be

performed, such as computed tomography or magnetic resonance imaging to rule out cerebral pathologies. Special attention should be given to children with respect to steroid prescription. Dentists, especially those who deal with children, should be aware of this disorder. The precise diagnosis of the cause of Bell's palsy and treating in its early stage helps in complete recovery of patient. The recurrence of Bell's palsy is rare in children and most of the patients recover in 3-4weeks.

### References

1. Aishwarya Balakrishnan. "Bell's Palsy: Causes, Symptoms, Diagnosis and Treatment J" Pharm. Sci. & Res. 2015;7(11):1004-1006.
2. Eviston TJ, Croxson GR, Kennedy PGE. "Bell's palsy: aetiology, clinical features and multidisciplinary care". J Neurol Neurosurg Psychiatry. 2015;86:1356-136
3. Shawna Rekshmy D' dharan. "Facial Palsy – A Case Report." J Pharm Sci Res. 2016;8(10):1206-1209.
4. Bianca Potterton. Bell's palsy: A Review" GP Registrar, Bridge Lane Surgery, London May/june 2015, 23-26.
5. McFarlin A, Peckler B. An unusual presentation of Bell's palsy: A case report and review of literature. J Emerg Trauma Shock. 2008;1(1):50-52.
6. Keels MA, Long LM Jr., Vann WF Jr., Facial nerve paralysis: report of

- two cases of Bell's palsy. *Am Acad Pediatr Dent.* 1987;9(1):58-63.
7. Bali PK, Diavter V, Kalaivanan D, Puttaswamy V. Bell's Palsy: A Report of Two Cases. *Int J Inf Res Rev.* 2016;3(3):1965-1968.
  8. Araujo MR, Azenha MR, Capelari, MM, Marzola C. Management of Bell's Palsy: A Report of 2 Cases. *JADC.* 2008;74(9):823-827.
  9. AE Noor, N Amin, MTH Chowdhury, TM Shanta. An unusual presentation of Facial paralysis: A case report. *Int J Appl Dent Sci.* 2016;2(1)03-05.
  10. 10. Andrezza M CT, Carla M d S, Larissa A d S T, Adenilson d S daF, Fernando P L, Marco O, et al. Treatment of Bell Palsy using Facial Exercises in Primary Health Care: A Case Report. *Biomed J Sci Tech Res.* 2018; 3:4-. BJSTR.MS.ID.000944.